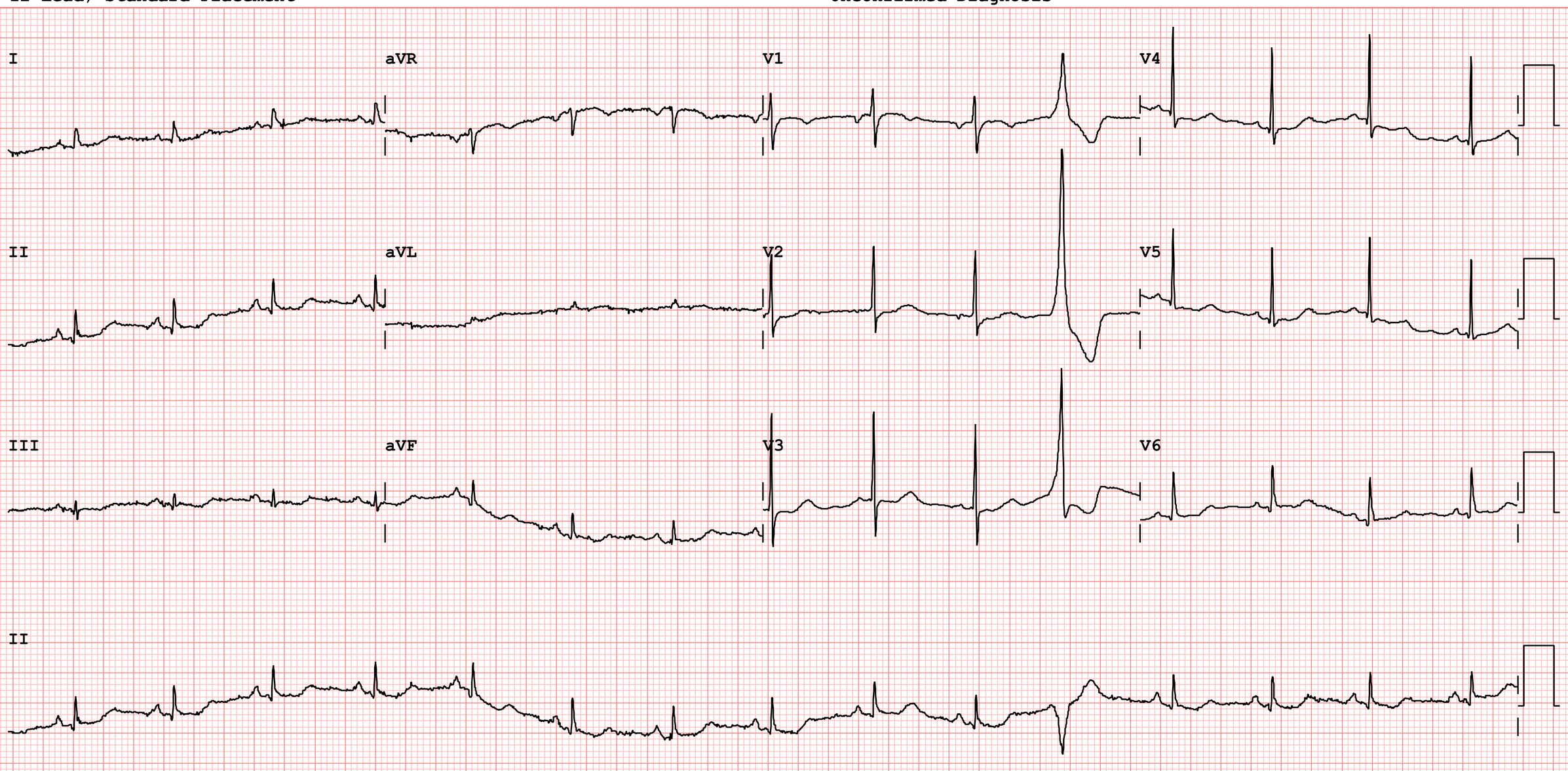
GONE SHASHIREKHA 25/02/2024 11:01:59

94 Years Female SRINIVASA HEART CENTRE,HNK,WGL.

Rate	91	. SINUS RHYTHM	normal P axis, V-rate 50- 99
RR	659	. VENTRICULAR PREMATURE COMPLEX	V complex w/ short R-R interval
PR	128	. LOW VOLTAGE, EXTREMITY LEADS	all extremity leads <0.5mV
QRSD	92	. ABNORMAL R-WAVE PROGRESSION, EARLY TRANSITION	QRS area>0 in V2
QT	371	. MINIMAL ST DEPRESSION, ANTEROLATERAL LEADS	ST <-0.04mV, I aVL V2-V6
QTcB	457	. BASELINE WANDER IN LEAD(S) II,aVF,V5,V6	
QTcF	426		
--AXIS--			
P	62		
QRS	36		
T	51		

- BORDERLINE ECG -

12 Lead; Standard Placement Unconfirmed Diagnosis



Device: Speed: 25 mm/sec Limb: 10 mm/mV Chest: 10.0 mm/mV F 60~ 0.15-150 Hz 100B CL P?